

Long follow-up of a restored premolar in maxilla

Arturo Llobell Spain





Case description

57-month follow-up NobelParallel™ CC **Implant**

Patient

80 years, female, healthy dentition

Clinical situation

Medium to soft bone at healed site 14

Surgical solution

Full flap, NobelParallel™ CC

Restorative solution

NobelProcera® Zirconia Abutment and Coping

Surgery date

July 2014

Total treatment time

4 years 9 months

Tooth position

14

Patient presented with a missing premolar and received NobelParallel™ CC implant upon raising a full flap, followed by the restoration with a NobelProcera® zirconia abutment and coping. Long-term follow-up demonstrates good bone and soft-tissue stability.



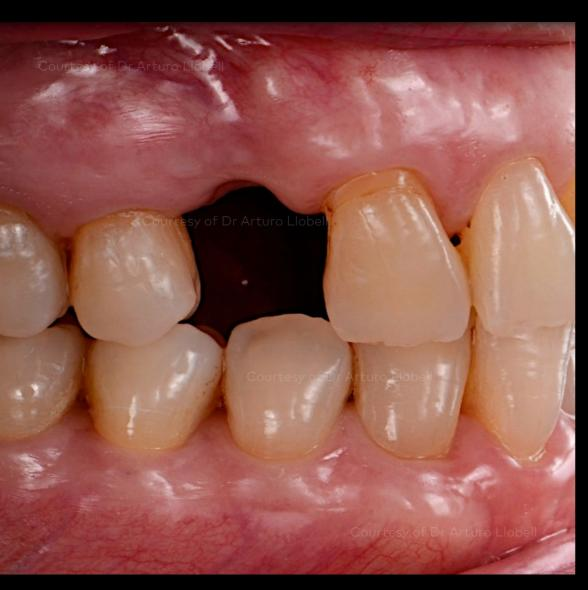

Healed site 14 with slight bone loss at position. Soft tissue recession on site 13 is not a concern for the patient

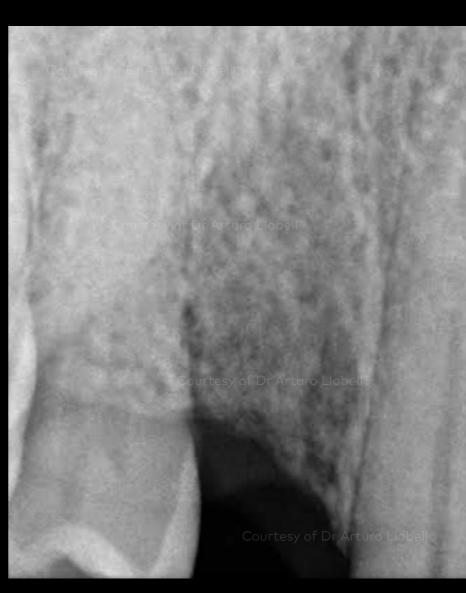

Panoramic X-ray taken before the surgery

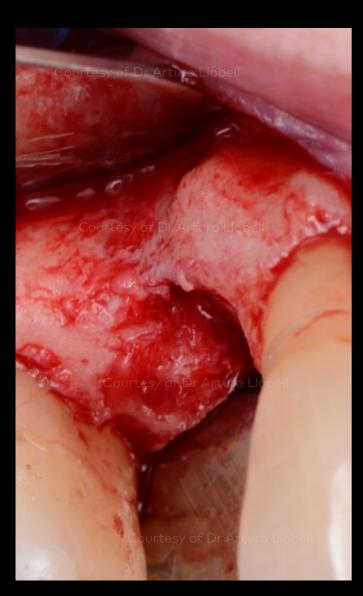

Surgical site with flap raised. Moderate bone quality is visible

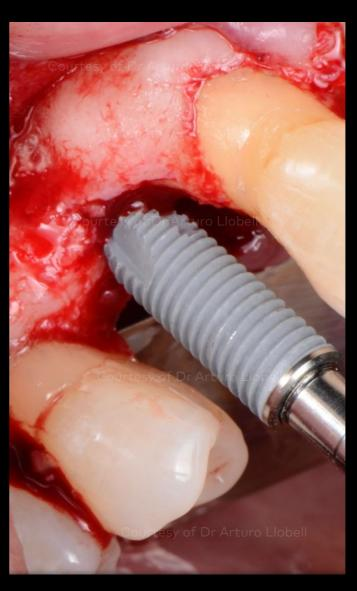

Placing the NobelParallel™ CC RP 4.3x11.5 implant. Insertion torque: 28 Ncm

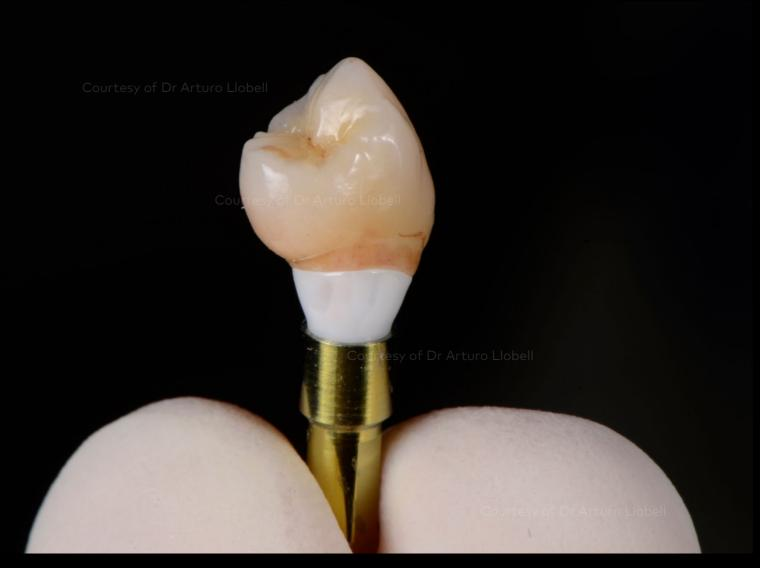

NobelProcera® crown FCZ with porcelain on NobelProcera® abutment

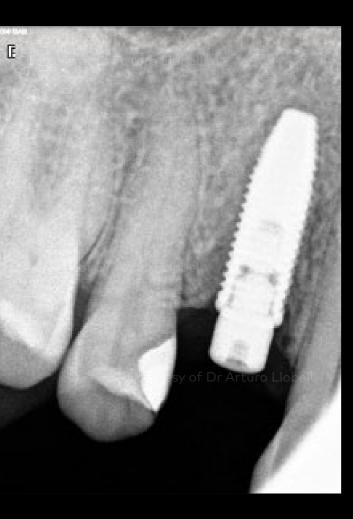

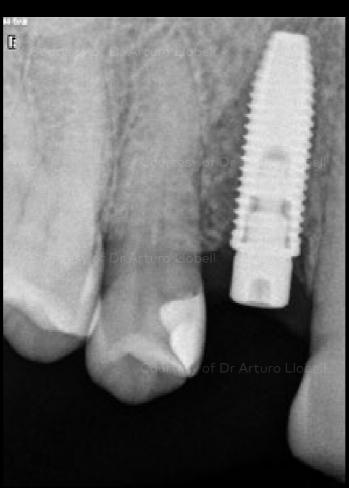

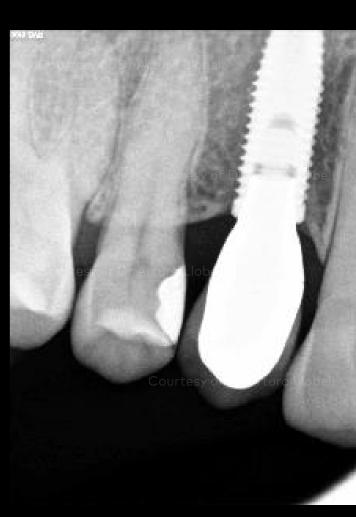

X-rays taken at the day of surgery, at 4 and 54 months after the surgery

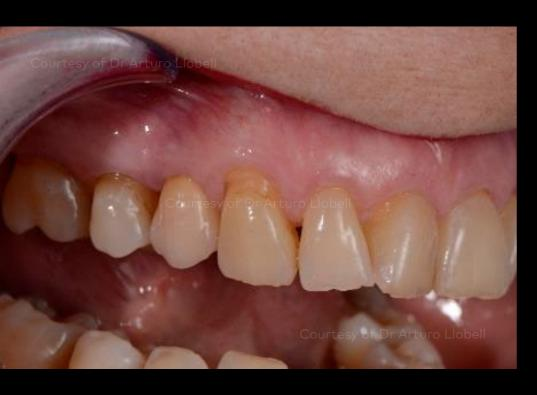

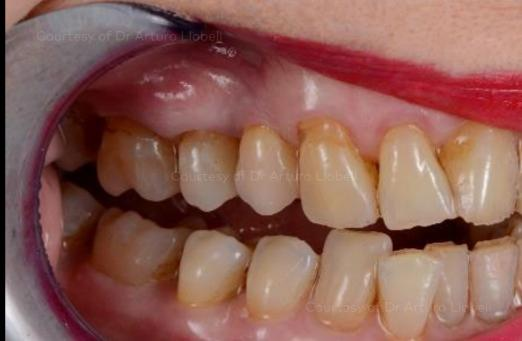

Clinical view at 12 and 54 months after the surgery

Case courtesy of Arturo Llobell



GMT 64628 GB 1910 © Nobel Biocare Services AG, 2019. All rights reserved. Nobel Biocare, the Nobel Biocare logotype and all other trademarks are, if nothing else is stated or is evident from the context in a certain case, trademarks of Nobel Biocare. Please refer to nobelbiocare.com/trademarks for more information. Product images are not necessarily to scale. Disclaimer: Some products may not be regulatory cleared/released for sale in all markets. Please contact the local Nobel Biocare sales office for current product assortment and availability. For prescription use only. Caution: Federal (United States) law restricts this device to sale by or on the order of a licensed clinician, medical professional or physician. See Instructions For Use for full prescribing information, including indications, contraindications, warnings and precautions. Nobel Biocare does not take any liability for any injury or damage to any person or property arising from the use of this clinical case. This clinical case is not intended to recommend any measures, techniques, procedures or products, or give advice, and is not a substitute for medical training or your own clinical judgement as a healthcare professional. Viewers should never disregard professional medical advice or delay seeking medical treatment because of something they have seen in this clinical case. Full procedure is not shown. Certain sequences have been cut.