CLINICAL CASE



Vertical ridge augmentation of the anterior maxilla using creos[™] syntoprotect mesh

Dr. Istvan Urban DMD, MD, PhD



Dr. Istvan Urban

Patient 34-year-old female patient, healthy.

Clinical situation

Several failed bone graft surgeries in the history. Severe asymmetry and lack of lip support because of the underlying bone defect. Very unhappy with her facial appearance.

Surgical solution Vertical ridge augmentation of the anterior maxilla; implant placement

Restorative solution Implant bridge

Products used creos[™] syntoprotect mesh, Nobel Biocare N1[™] implant system

Surgery date 2020

Total treatment time

17 months in 2020

Tooth positions #22, #24



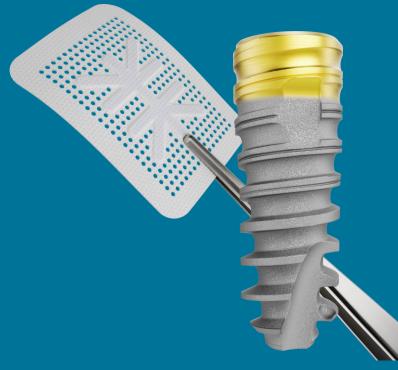

Initial clinical	Treatment	Surgical	Restorative	Outcome
situation	planning	procedure	procedure	

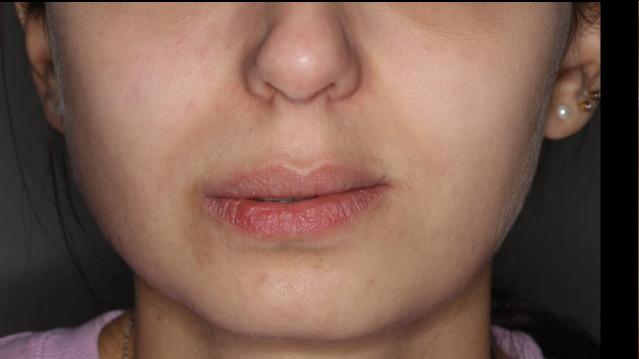

Labial view of the face demonstrates severe asymmetry and lack of lip support because of the underlying bone defect.

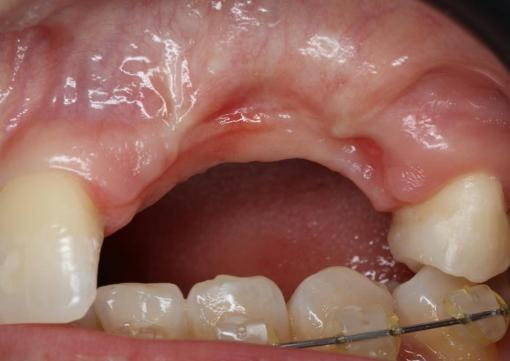

Labial view of severe vertical defect of the anterior maxilla involving three teeth.

Initial clinical	Treatment	Surgical	Restorative
situation	planning	procedure	procedure

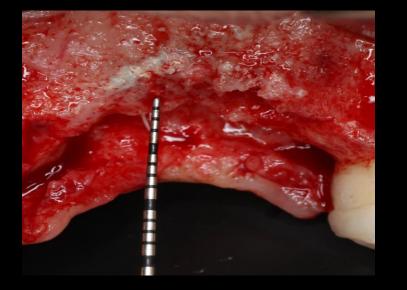

Labial view of the defect after flap elevation.

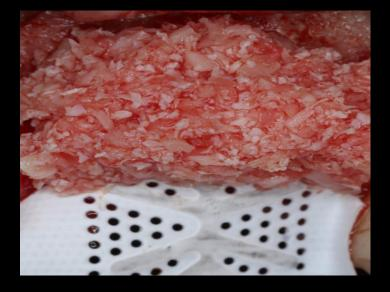

Labial view of a particulate bone graft composing of a 1:1 ratio of autogenous bone and a xenogenic bone graft. creos syntoprotect mesh was fixated before the graft was applied.

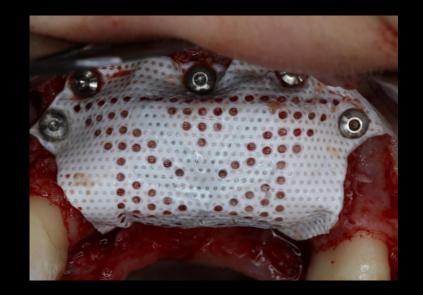

Outcome

Labial view of the membrane after complete fixation. Several titanium pins were utilized for the fixation.

Initial clinical	Treatment	Surgical	Restorative	Outcome
situation	planning	procedure	procedure	

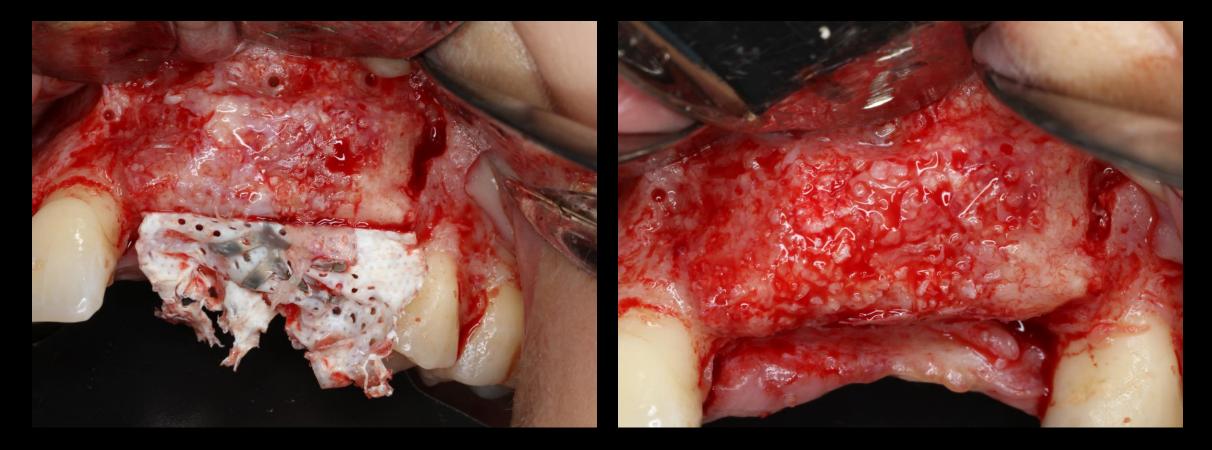

Labial view at membrane removal after 8 months of uneventful healing.

Labial view of the regenerated bone demonstrating a complete vertical and horizontal bone gain.

Initial clinical	Treatment	Surgical	Restorative	Outcome
situation	planning	procedure	procedure	

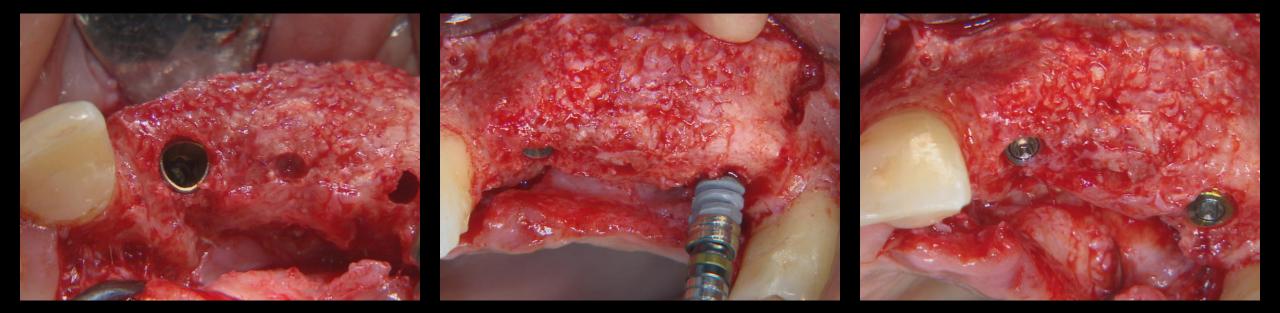

Labial and occlusal views of defect during implant placement. Two Nobel Biocare N1™ implants were placed.

Initial clinical	Treatment	Surgical	Restorative	Outcome
situation	planning	procedure	procedure	

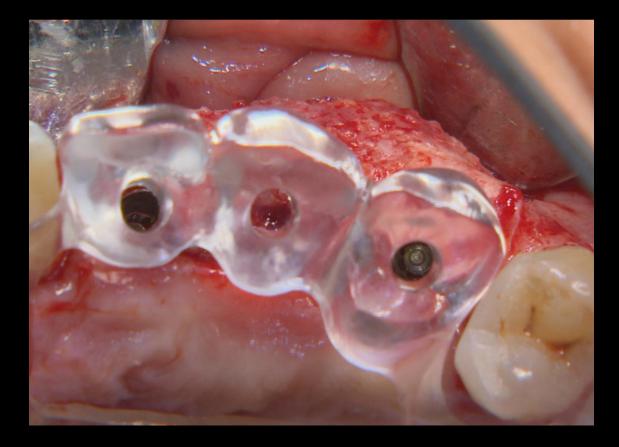

Occlusal view of a surgical guide in place demonstrating good prosthetic positions of the implants.

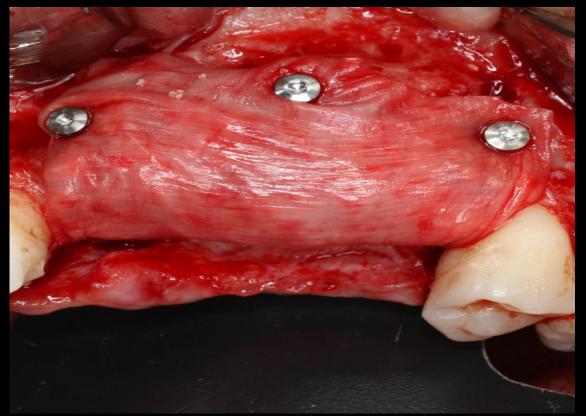

Labial view of a protection layer of bone graft called a "mini sausage." 20% autograft and 80% xenograft were utilized for this graft. The collagen membrane was fixated with titanium pins. The goal of the graft was to protect the newly formed bone from any resorption.

Initial clinical	Treatment	Surgical	Restorative	Outcome
situation	planning	procedure	procedure	

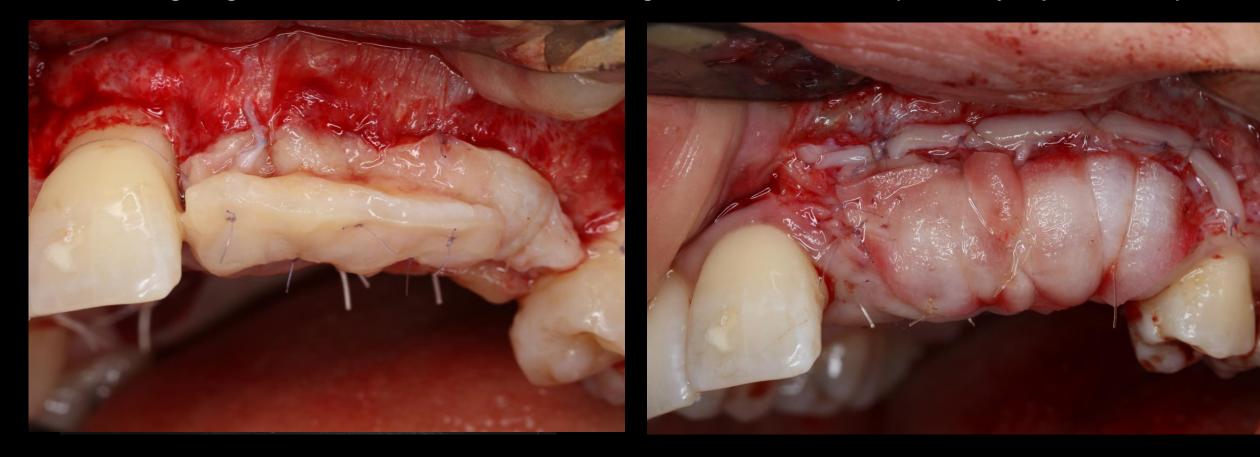

A double layer, Iceberg connective tissue graft was placed over the implants to increase tissue thickness.

A strip gingival graft harvested from the labial gingiva was utilized in combination with the collagen matrix to reconstruct the vestibule and keratinized tissue.

Initial clinical	Treatment	Surgical	Restorative	Outcome
situation	planning	procedure	procedure	

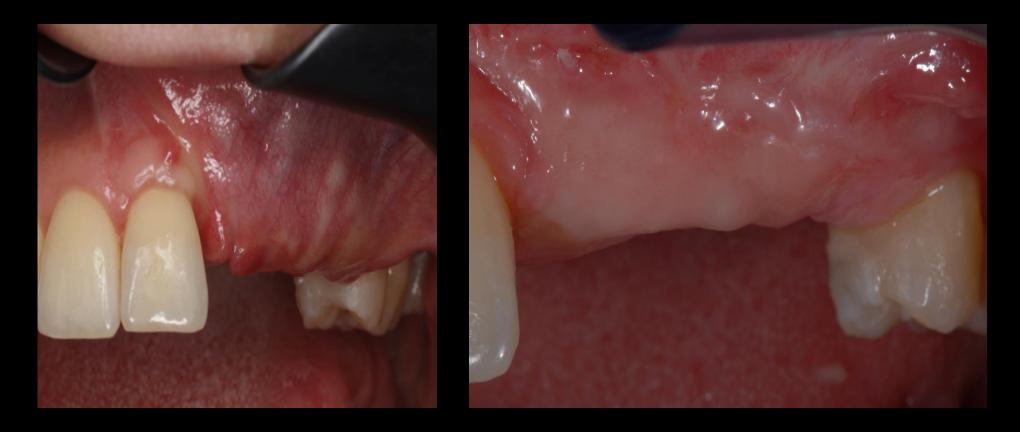

Labial view of the reconstructed soft tissue demonstrating a natural color.

Initial clinical	Treatment	Surgical	Restorative	Outcome
situation	planning	procedure	procedure	

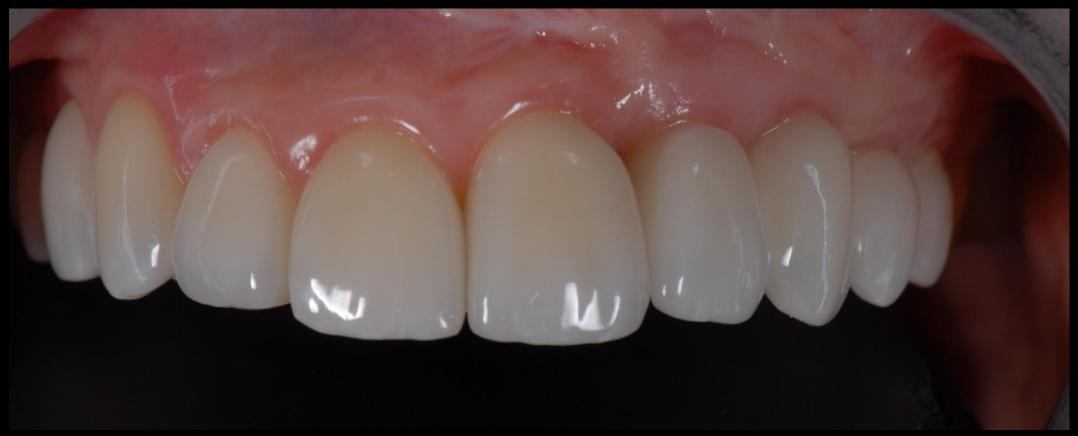

Labial view of the final restoration in place.

Initial clinical situation

Treatment planning

Surgical procedure Restorative procedure

Outcome

Vertical ridge augmentation of the anterior maxilla utilizing reinforced PTFE mesh (creos[™] syntoprotect mesh)

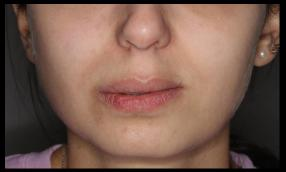

Before

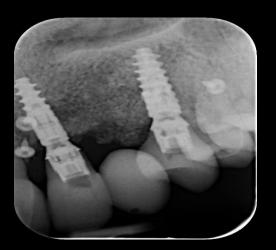

Periapical radiographs demonstrate good bone stability after loading.

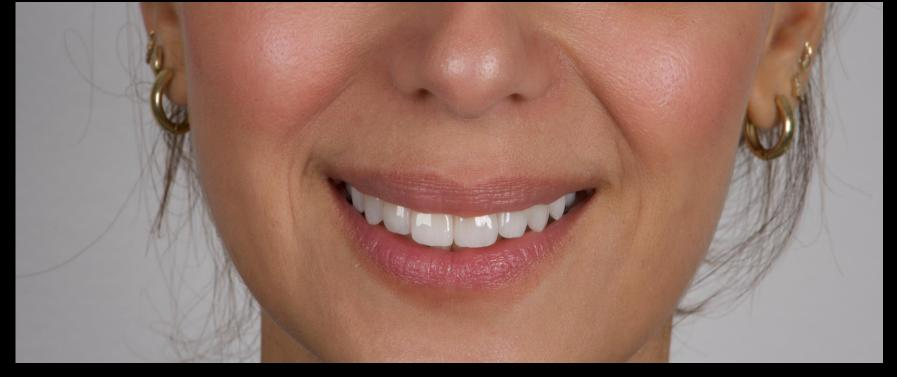

After: Facial view demonstrates beautiful lip support and symmetry after treatment.

Case courtesy of Dr. Istvan Urban



GMT90923 © Nobel Biocare Services AG, 2024. All rights reserved. Distributed by: Nobel Biocare.

Disclaimer: Nobel Biocare, the Nobel Biocare logotype and all other trademarks are, if nothing else is stated or is evident from the context in a certain case, trademarks of Nobel Biocare. Please refer to nobelbiocare.com/trademarks for more information. Product images are not necessarily to scale. All product images are for illustration purposes only and may not be an exact representation of the product.

Some products may not be regulatory cleared/released for sale in all markets. Please contact the local Nobel Biocare sales office for current product assortment and availability. Caution: Federal (United States) law or the law in your jurisdiction may restrict this device to sale by or on the order of a dentist or a physician. See Instructions For Use for full prescribing information, including indications, warnings and precautions.

creos syntoprotect mesh is manufactured for/by Osteogenics Biomedical, 4620 71st St Bldg 78, Lubbock, TX 79424, United States and distributed by Nobel Biocare Services AG.

Not all medical devices used during surgery are Nobel Biocare devices. Nobel Biocare recommends that manufacturer's IFUs are followed. Full procedure is not shown. Certain sequences have been cut. Please refer to applicable IFUs for full instructions.