





### **Patient**

57-year-old, female, no health problems, good oral health

## **Clinical situation**

Patient seeking restoration of a healed premolar and molar site following extraction, with a single dehiscence defect.

## Surgical solution

NobelPearl™ Tapered dental implant system RP 4.2 x 10 mm

#### **Restorative solution**

NobelPearl Abutment Straight Inter-X RP 1 mm with splinted monolithic zirconia crowns

**Surgery date**July 2018

**Total treatment time** 4 months

**Tooth position** 45, 46 (FDI system)

"Handling of the NobelPearl implant is easy, and the outcome is clinically reliable. These are the most important factors for a successful integration of ceramic implants in daily dental practice."



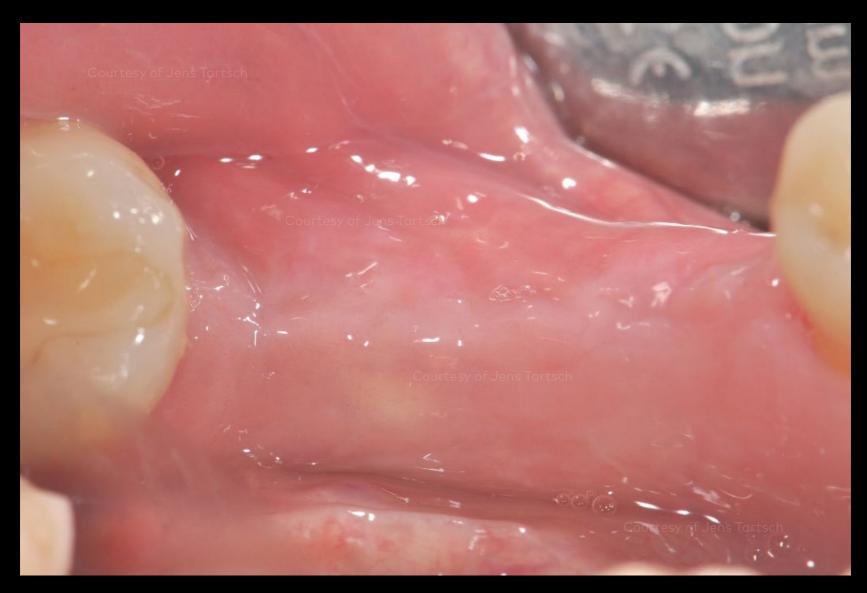

Healed site following extraction of teeth in positions 45 and 46, 3 months and 1 year before surgery, respectively.

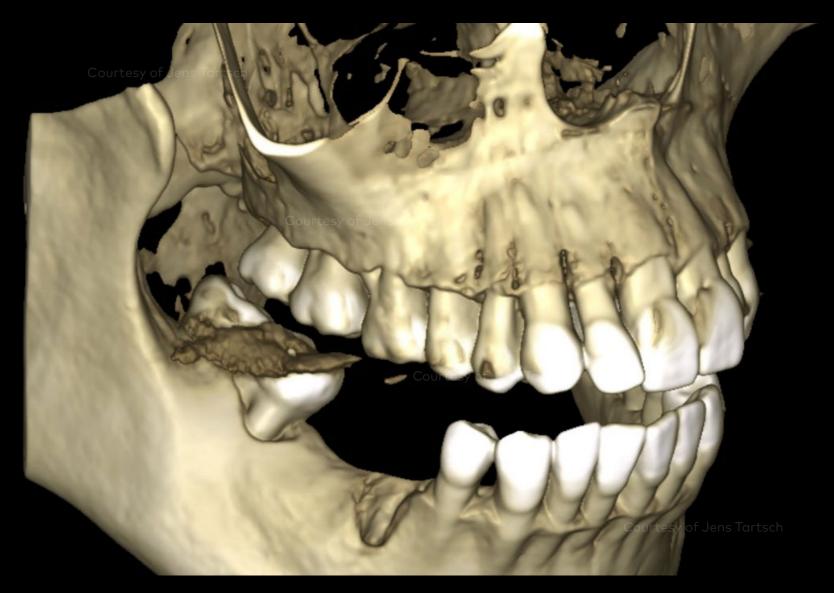

Presurgical cone beam computed tomography showed lateral defect near tooth position 45.

Surgical procedure

Restorative procedure

Outcome

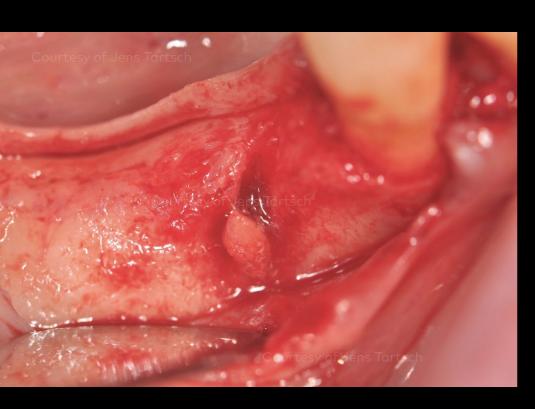

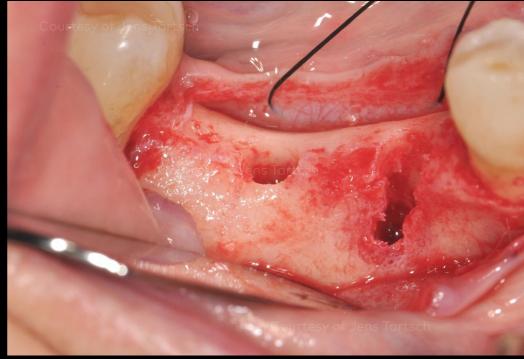

Cleaning of the alveolar bone at tooth position 45.

Suitable bone for implant insertion at tooth position 46, and lateral defect at position 45.

Surgical procedure

Restorative procedure

Outcome

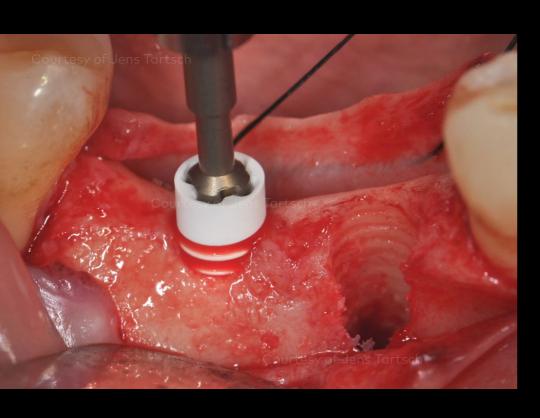

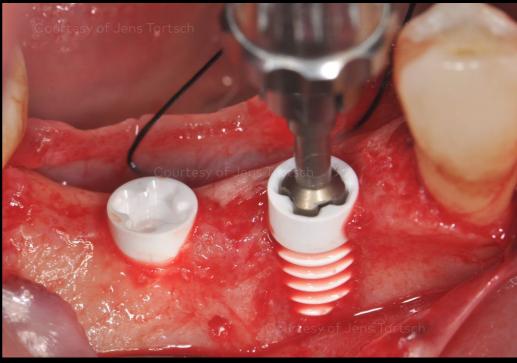

Manual insertion of NobelPearl Tapered RP 4.2 x 10 mm using NobelPearl Implant Driver Inter-X following preparation of both sites.

Both implants with partially machined collar were inserted 0.6 mm supracrestal. Primary stability was good.

Surgical procedure

Restorative procedure

Outcome

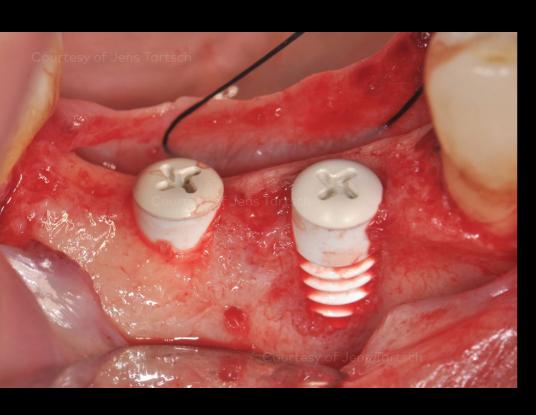

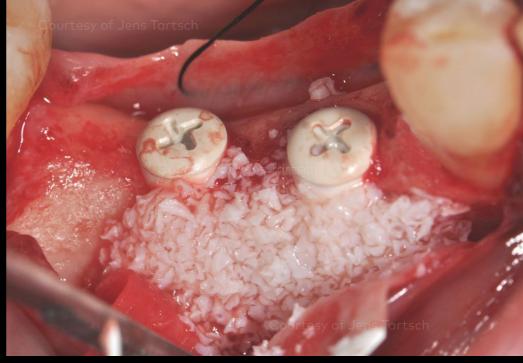

NobelPearl Cover Screw Inter-X in situ.

Horizontal augmentation using deproteinized bovine bone.

Surgical procedure

Restorative procedure

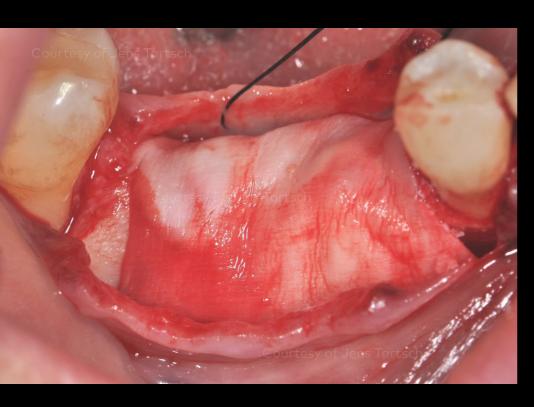

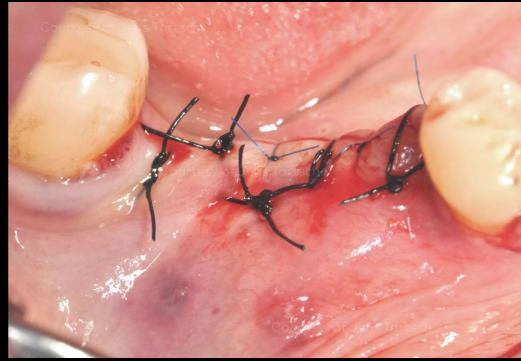

Implants covered with a resorbable collagen membrane.

With a two-piece implant system, primary wound closure is possible.

Surgical procedure

Restorative procedure

Outcome

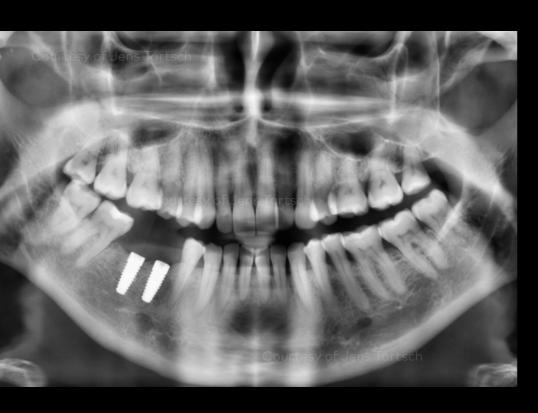

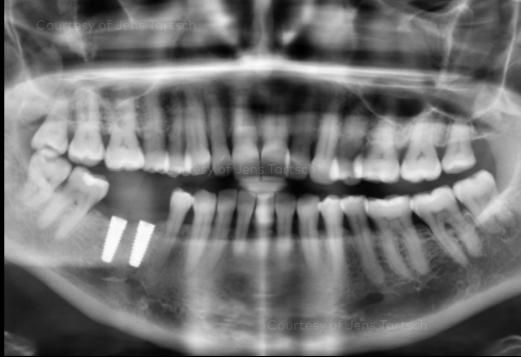

Orthopantomogram (OPG) at surgery.

3-month post-surgical OPG control, before restorative procedure.

Surgical procedure Restorative procedure

Outcome

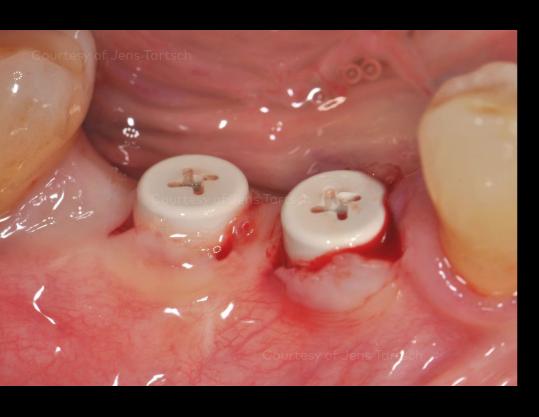

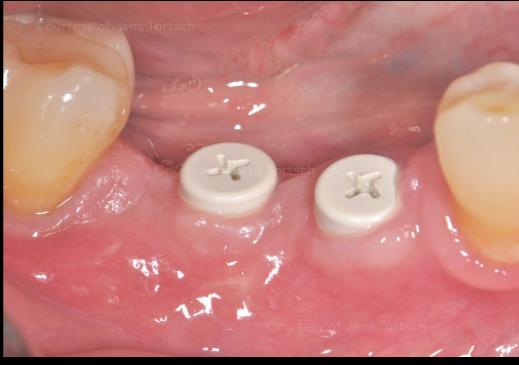

Re-entry after 3 months for placement of two NobelPearl Healing Abutment Inter-X, with a small roll flap.

Soft tissue two weeks after re-entry.

Surgical procedure

Restorative procedure

Outcome

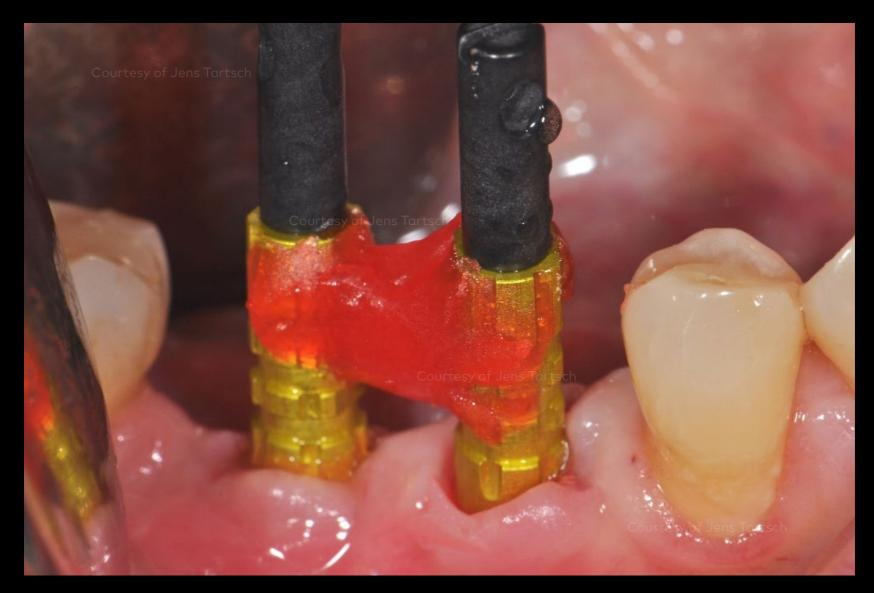

NobelPearl Impression Coping Open Tray Inter-X placed on implants and splinted for precision.

Surgical procedure

Restorative procedure

**Outcome** 

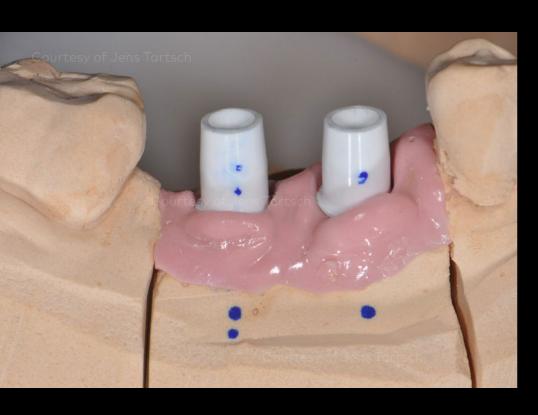

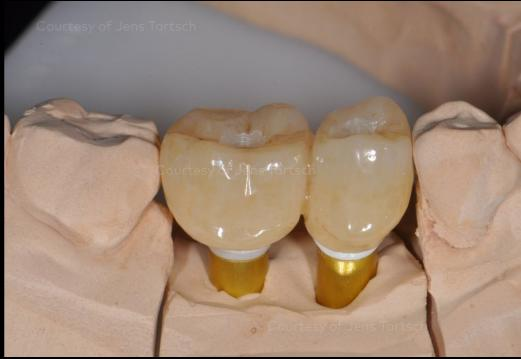

NobelPearl Abutment Straight Inter-X placed on the master cast with gingiva mask.

Monolithic zirconia crowns placed on the master cast. For stability and because of the augmentation at position 45, the crowns are splinted.

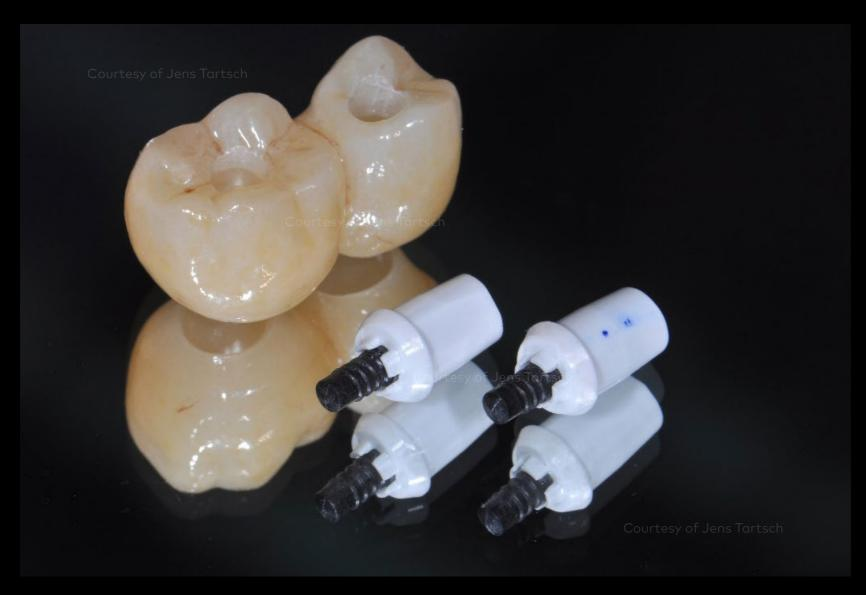

Final restoration and abutments before insertion.

Surgical procedure

Restorative procedure

Outcome

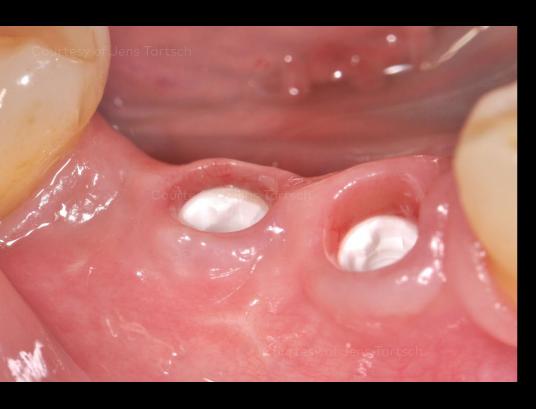

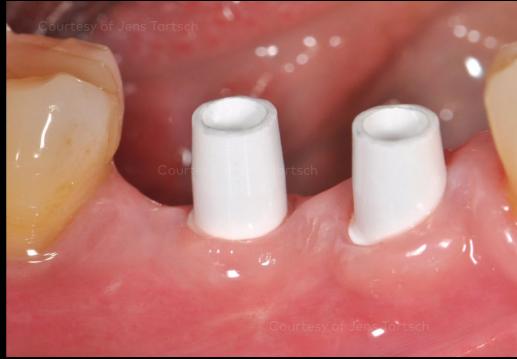

Healthy and thick keratinized peri-implant mucosa seen following removal of the NobelPearl Healing Abutment Inter-X.

Try-in of the NobelPearl abutments.

Surgical procedure

Restorative procedure

Outcome

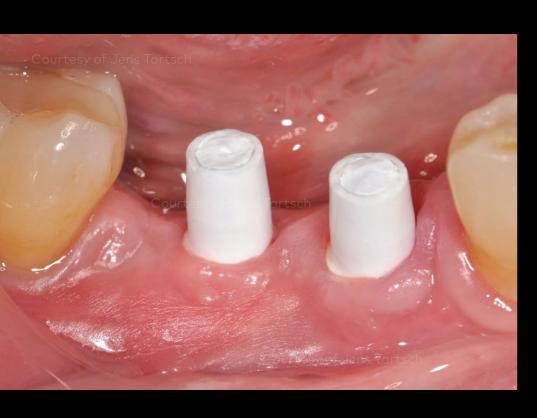

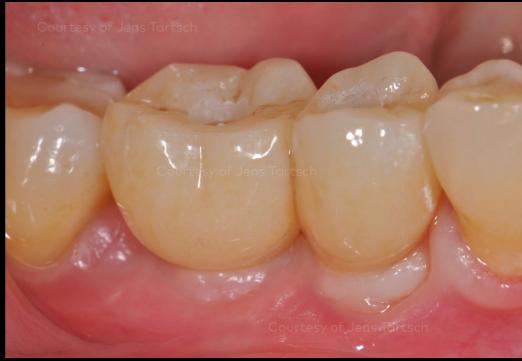

The screw channels were sealed with Teflon, and abutments prepared for cementation.

Restorations cemented to the abutments.

Surgical procedure

Restorative procedure

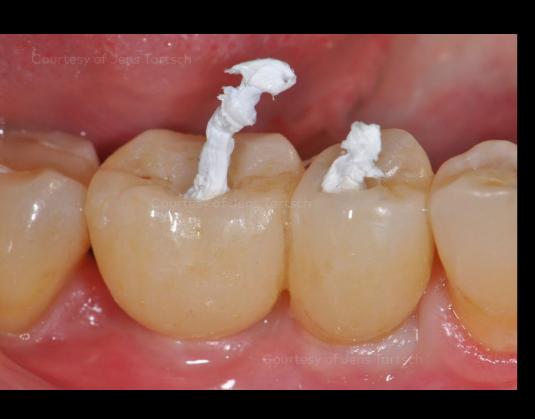

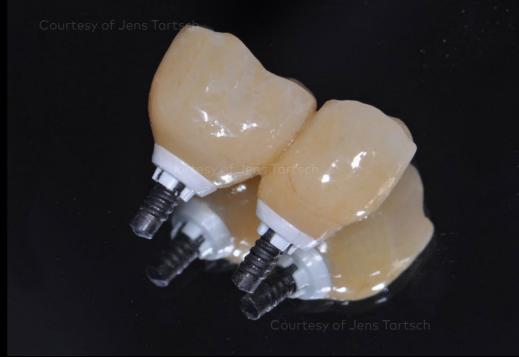

After cementation, Teflon can be removed through the screw channel.

The final restoration was taken out of the mouth for cleaning.

Surgical procedure

Restorative procedure

Outcome

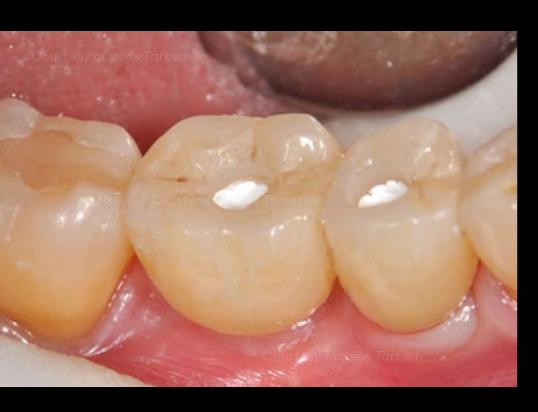

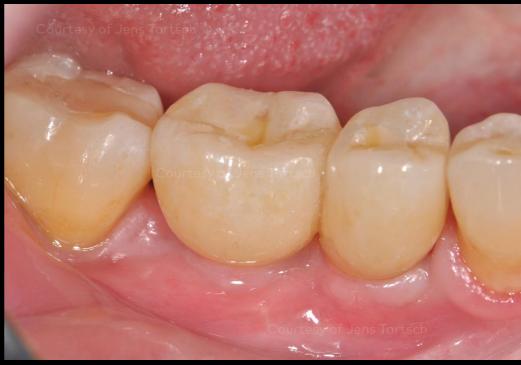

For the final installation of the restoration the VICARBO® screw is torqued at 25 Ncm and the screw channel is closed again with Teflon band.

Final restoration in situ after screw channel closure and sealing with composite to produce a 100% metal-free screw-retained restoration.

Initial clinical situation

Treatment planning

Surgical procedure

Restorative procedure

Outcome

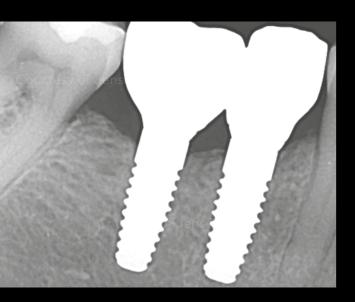

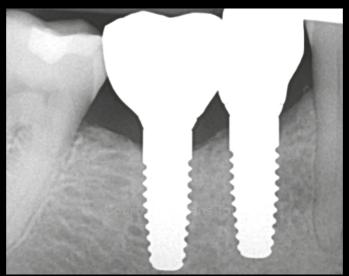

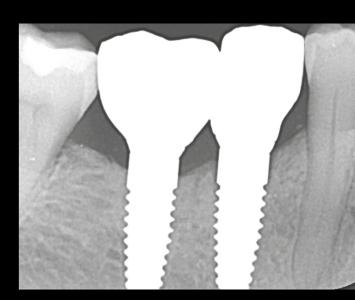

X-ray control after delivery of restoration.

X-ray control 6 months after loading which shows a stable bone level.

1-year follow-up which shows stable bone and even bone gain.

Initial clinical situation

Treatment planning

Surgical procedure

Restorative procedure

Outcome

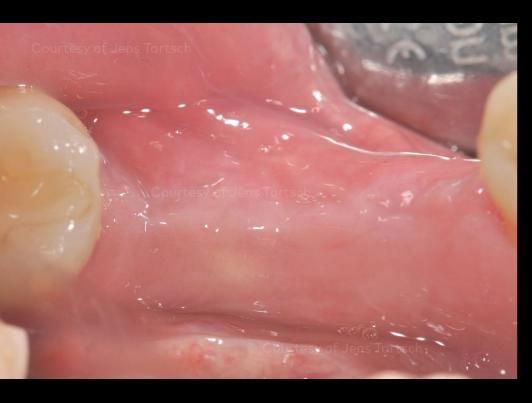

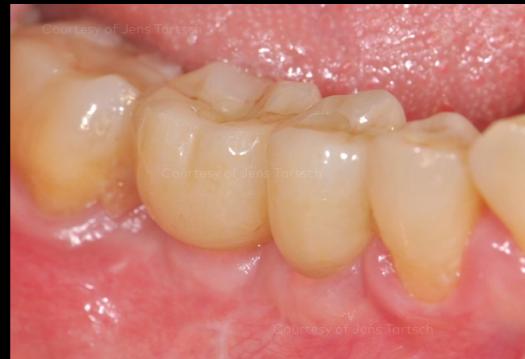

Before treatment.

Excellent esthetic outcome at 1-year follow-up.

Note the healthy soft tissue and natural looking prostheses.

Initial clinical situation

Treatment planning

Surgical procedure

Restorative procedure

Outcome

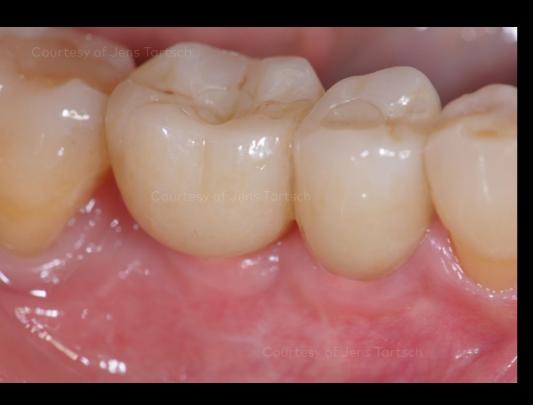

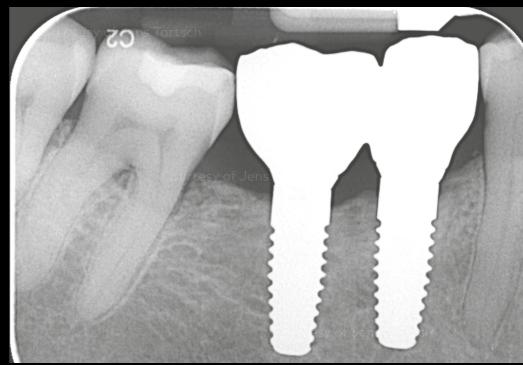

Marginal bone stability and great soft tissue response at 4.5-year follow-up.

# Case courtesy of Dr. Jens Tartsch



GMT 82243 GB 2211 © Nobel Biocare Services AG, 2022. All rights reserved. NobelPearl™ distributed by: Nobel Biocare. Legal manufacturer: Dentalpoint AG, Bodenäckerstrasse 5, 8957 Spreitenbach, Switzerland. VICARBO and ZERAFIL are trademarks of Dentalpoint AG. Nobel Biocare, the Nobel Biocare logotype and all other trademarks are, if nothing else is stated or is evident from the context in a certain case, trademarks of Nobel Biocare. Please refer to nobelbiocare.com/trademarks for more information. Product images are not necessarily to scale. All product images are for illustration purposes only and may not be an exact representation of the product. Disclaimer: Some products may not be regulatory cleared/released for sale in all markets. Please contact the local Nobel Biocare sales office for current product assortment and availability. For prescription use only. Caution: Federal (United States) law restricts this device to sale by or on the order of a licensed clinician, medical professional or physician. See Instructions For Use for full prescribing information, including indications, contraindications, warnings and precautions.