Science First | Clinical study

# Excellent marginal bone response and healthy soft tissue for the All-on-4<sup>®</sup> treatment concept with Xeal<sup>™</sup> and TiUltra<sup>™</sup> surfaces

1-year results from a prospective clinical trial: Pilot study





Low marginal bone remodeling and very good soft tissue health with NobelParallel CC TiUltra implants and Multi-unit Abutments Xeal, placed according to the All-on-4<sup>®</sup> treatment concept.

Ferro A, De Araújo Nobre M. All-on-4 concept using TiUltra surface implants and Multi-unit Xeal abutments: Pilot study report. Clin Oral Implant Research 2021; 32(S22):59.

#### Study design

Prospective, single-center

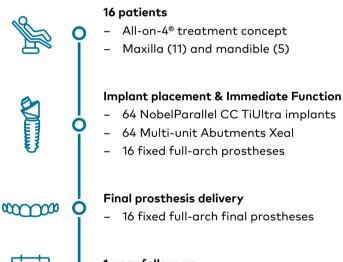

1-year follow-up16 patients evaluated

#### **Clinical relevance**

- Very high implant and prosthetic survival with the All-on-4<sup>®</sup> treatment concept using TiUltra implants and Xeal abutments.
- Excellent marginal bone response combined with good and stable soft tissue health can be achieved with TiUltra implants and Xeal abutments for Immediate Function full-arch restorations.

## The results

- 100% cumulative implant survival and prosthetic success.
- **Low marginal bone remodeling** with a mean of -0.46 mm from implant insertion to 1 year.

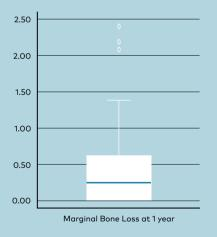

- Healthy and stable soft tissue response, with the low median sulcus bleeding index of 1 (isolated bleeding spots visible when a periodontal probe is passed along the gingival margin) and mild plaque accumulation at at the 1-year follow-up.
- No biological complications.

## Sample clinical case from the study

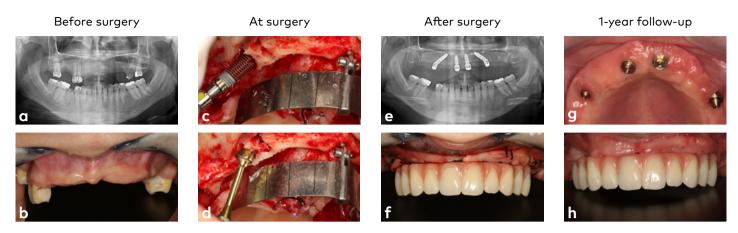

A 53-year-old female with failing dentition and severe bone atrophy in the maxilla (a,b) was treated according to the All-on-4<sup>®</sup> treatment concept with four NobelParallel CC TiUltra implants and Multi-unit Abutments Xeal (c-e). A temporary prosthesis, Malo Clinic all-acrylic bridge, was placed on the day of surgery (f) while the final prosthesis, Malo Clinic acrylic bridge on NobelProcera implant bar, was placed 3 months later. At 1 year, the patient shows excellent soft tissue health around the final restoration (g,h).

Images courtesy of Dr Ana Ferro. Video of the case available from the QR code below.

# Xeal and TiUltra are well-documented, clinically proven surfaces

In published studies as of February 2022

235 patients377 TiUltra implants



Xeal and TiUltra surfaces show low marginal loss and healthy soft tissue response with the All-on-4® treatment concept

#### More to explore



Failing dentition and
severe bone atrophy
in the maxilla
Clinical case video







nobelbiocare.com/surface

GMT 78630 © Nobel Biocare Services AG, 2022. All rights reserved. Nobel Biocare, the Nobel Biocare logotype and all other trademarks are, if nothing else is stated or is evident from the context in a certain case, trademarks of Nobel Biocare. Please refer to nobelbiocare.com/trademarks for more information. Product images are not necessarily to scale. All product images are for illustration purposes only and may not be an exact representation of the product. Disclaimer: Some products may not be regulatory cleared/released for sale in all markets. Please contact the local Nobel Biocare sales office for current product assortment and availability. See Instructions For Use for full prescribing information, including indications, contraindications, warnings and precautions

