CLINICAL CASE



Full-arch edentulous restoration with immediate loading, using X-Guide® and FastMap® navigated photogrammetry for 3D printed provisional

Dr. Alberto Pitino Italy



Dr. Alberto Pitino

Patient description:

- 53 years old, male,
- no systemic disease,
- no oral pathology,
- presents with esthetic and functional complaints,

Clinical situation:

Loss of vertical dimension, abrasions and erosions of residual teeth, missing and mobile teeth, root remnants in the maxilla and mandible affecting functional and esthetic results. Evident periodontitis, destructive caries and periapical inflammatory lesions.

Surgical solution:

Extraction of the upper remaining teeth and the compromised lower teeth, immediate implant placement with N1 [™] Implant System, using X-Guide® navigated surgery and FastMap® navigated photogrammetry, then immediate loading with temporary restorations printed with SprintRay printer.

Timing:

Immediate loading with printed temporary restoration placed on Multi-unit Abutment straight.

Surgery date(s):

First lower arch surgery: 01 July 2024 Second maxillary arch surgery: 26 July 2024

Total treatment time:

Phase 1 immediate provisionnalization

Tooth position(s):

Full-arch rehabilitation in the maxillary region and partial mandibular rehabilitation "FastMap® navigated

photogrammetry has enabled me to offer best of both worlds to my patients: accuracy in my surgical executions, and predictability for temporary productions postsurgery, significantly enhancing my treatments for full-arch rehabilitation cases." Dr. Alberto Pitino



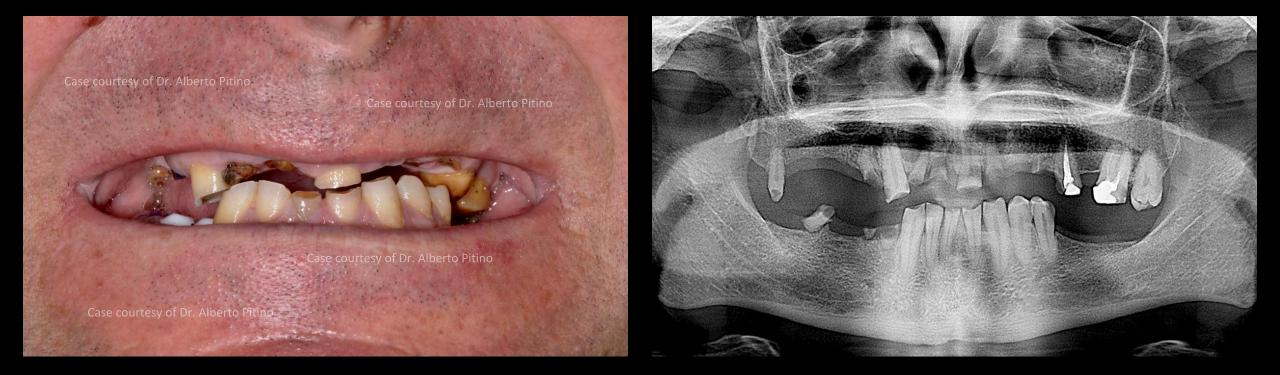

Initial situation

X-Ray initial situation







Right view

Left view

Frontal view

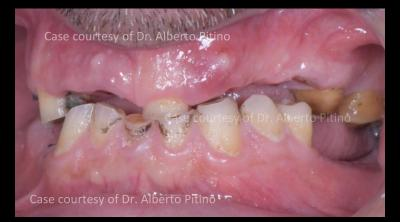

Occlusion left view Case courtesy of Dr. Alberto Pitino

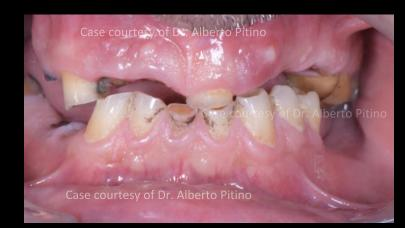

Occlusion frontal view

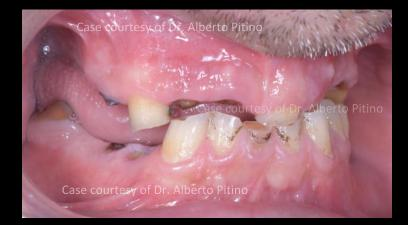

Occlusion right view

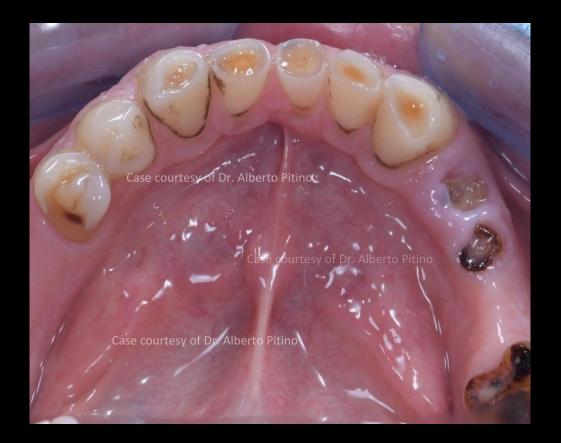

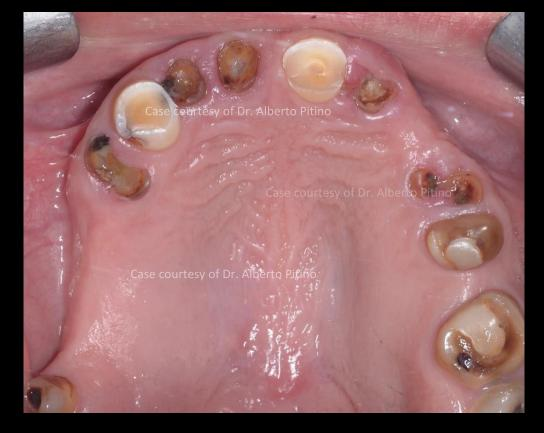

Mandible initial situation

Maxillary initial situation

Data Surgical **Post-surgical** Initial Treatment Immediate Phase 1 provisional situation collection planning procedure check-up scan

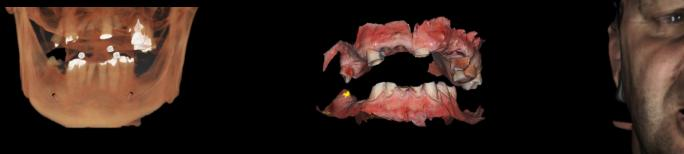

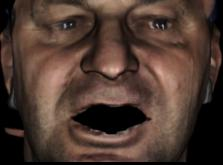

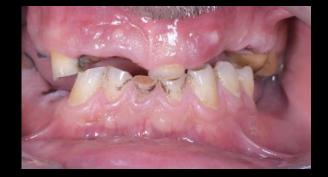

DICOM

PLY

Facial scan

Clinical pictures



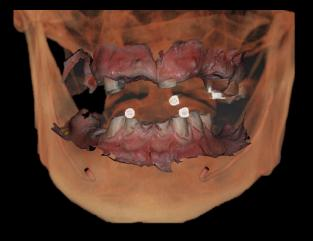

Merging DICOM & PLY

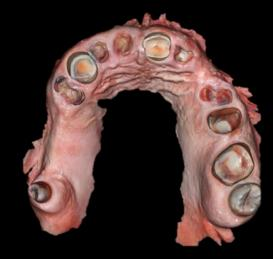

PLY Maxillary

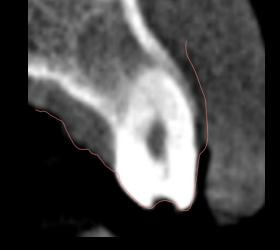

Cross section alignment between DICOM & PLY



Initial	Data	Treatment	Surgical	Post-surgical	Immediate	Phase 1
situation	collection	planning	procedure	scan	provisional	check-up

Prosthetically driven Implant planning in DTX Studio™ implant

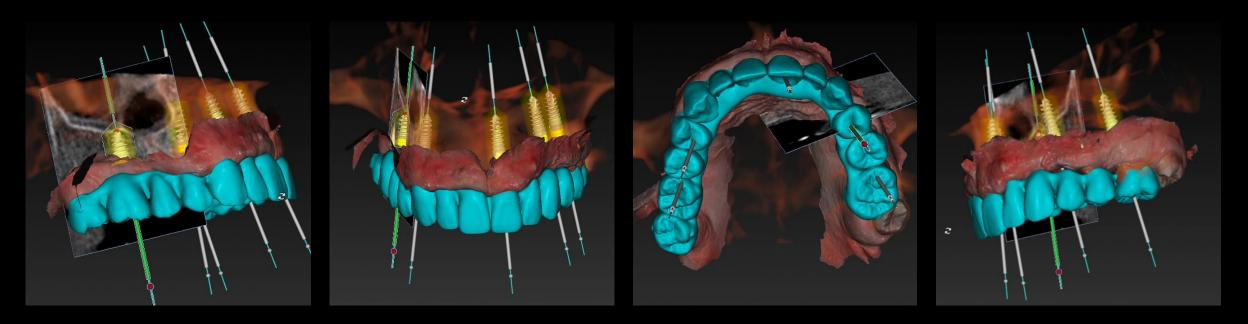

Right view

frontal view

Occlusal view

Left view

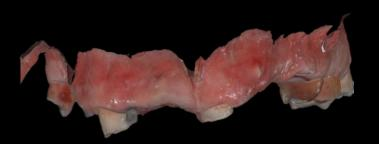

Pre-operational maxillary intraoral scan

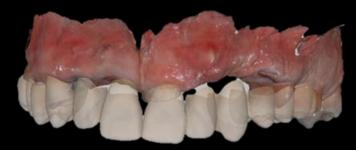

SmartSetup[™] function*

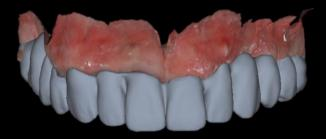

Virtual wax-up designed by the dental lab and made out of the SmartSetup™

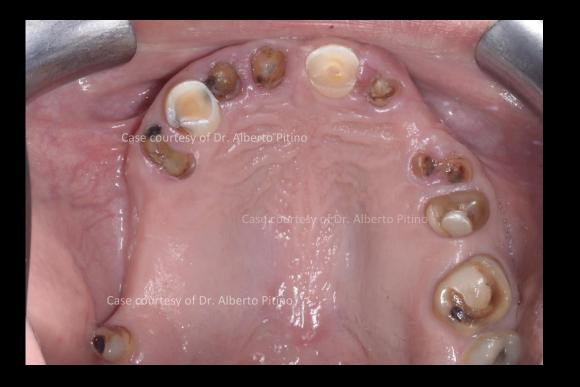

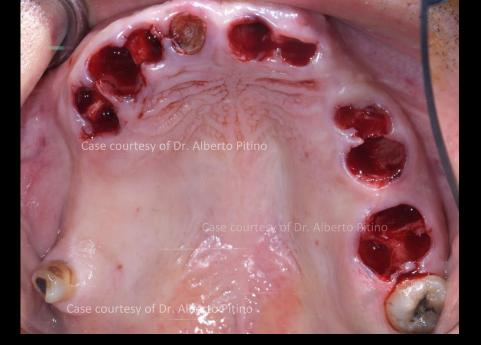

Maxillary before extraction

Maxillary after extraction



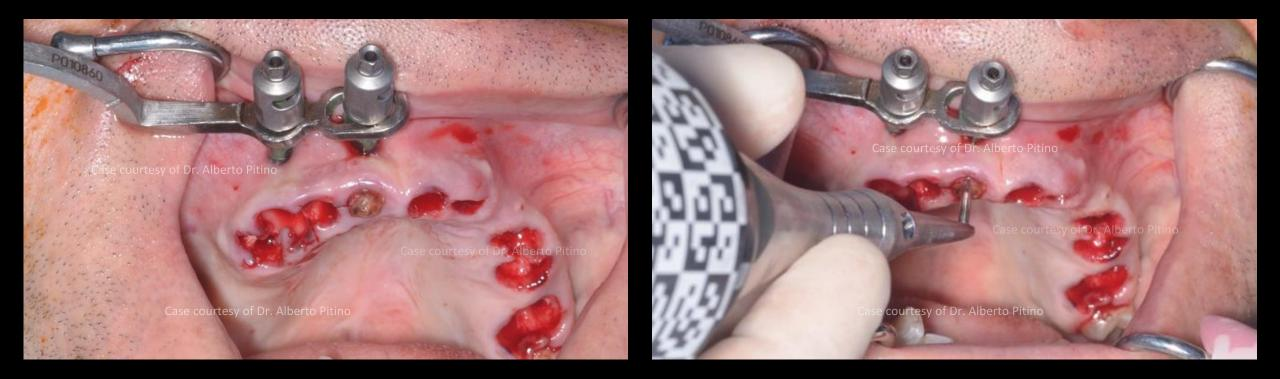

Fixing X-Guide® tracker with EDX screws in the patient's upper jaw to prepare for X-Mark® protocol register patient for X-Guide® surgery

Case courtesy of Dr. Alberto Pitino 12

Initial	Data	Treatment	Surgical	Post-surgical	Immediate	Phase 1
situation	collection	planning	procedure	scan	provisional	check-up

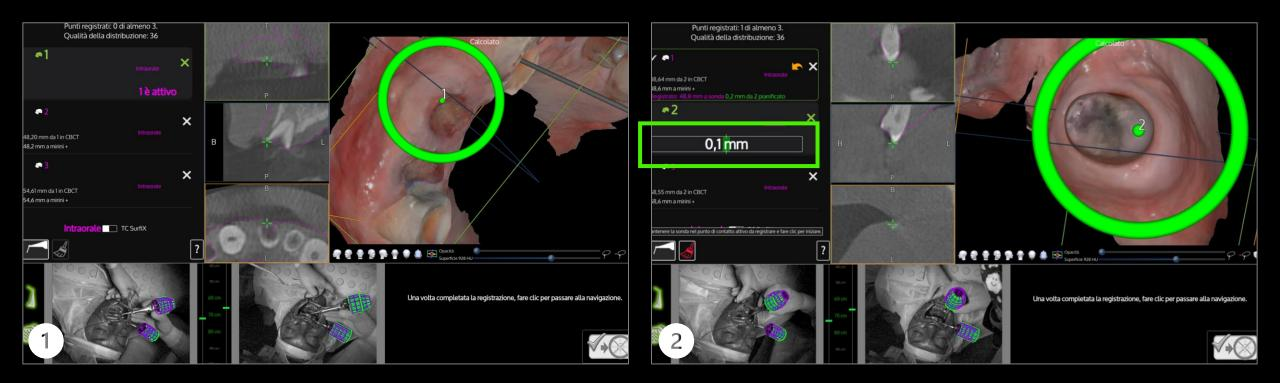

First reference point defined with X-Mark® protocol

Second reference point defined with the help of SmartMark. The user is shown how close to the point they are before registering

Initial	Data	Treatment	Surgical	Post-surgical	Immediate	Phase 1
situation	collection	planning	procedure	scan	provisional	check-up

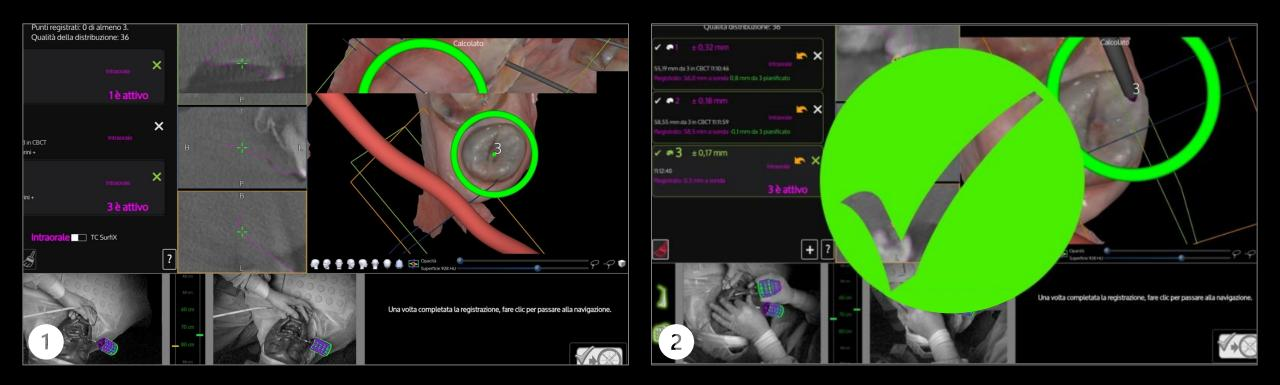

Third reference point defined with the help of SmartMark. The user is shown how close to the point they are before registering Reference validation

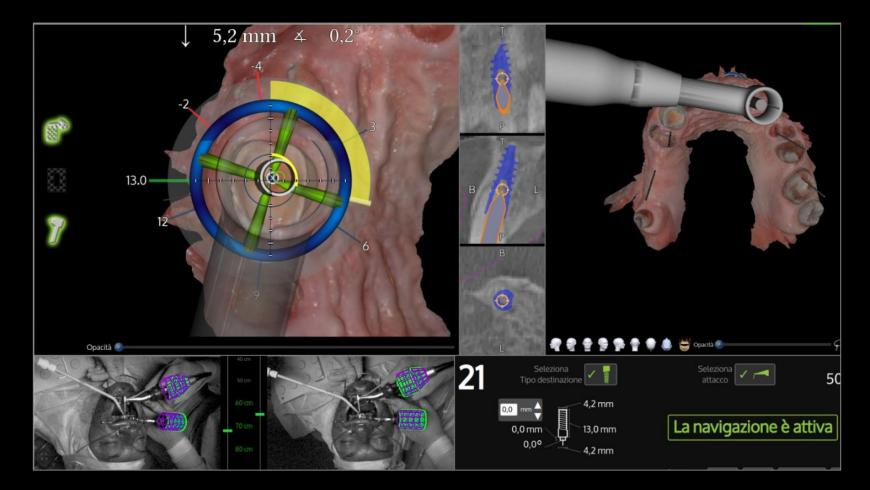

Third reference point defined with X-Mark protocol X-Guide® calibrated for surgery





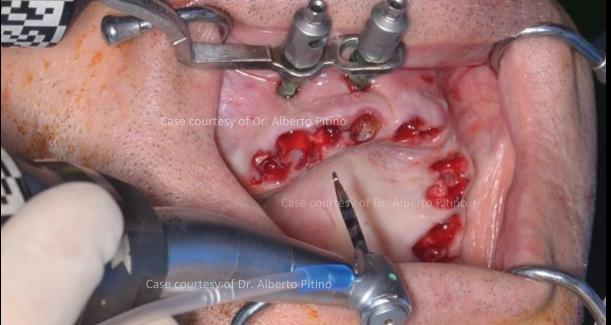

N1[™] implant system protocol starting with OsseoDirector drill calibration with X-Guide®

First drill performed with OsseoDirector™



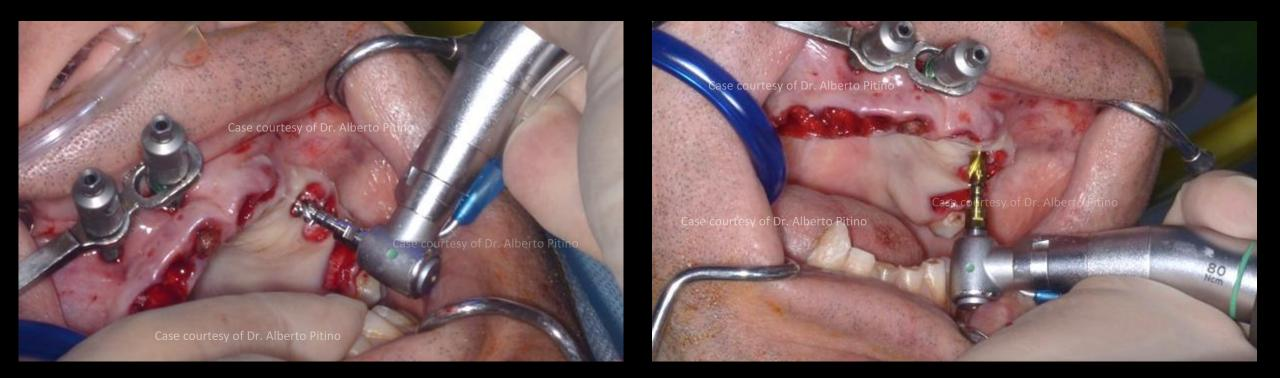

OsseoShaper[™] drill with slow speed drilling 50 rpm, and 40 Ncm torque limitation

Osseoshaper[™] 2 application if torque superior at 40 Ncm with Osseoshaper 1[™]

FastMap® navigated photogrammetry workflow

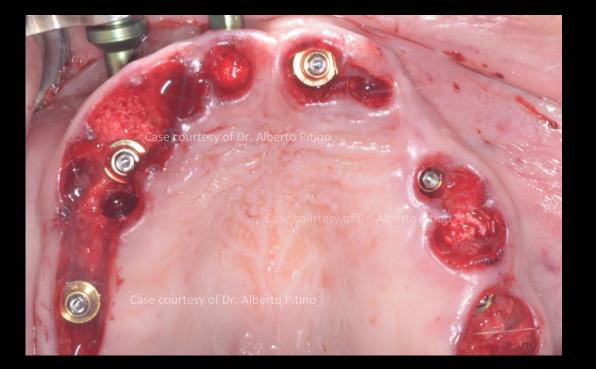

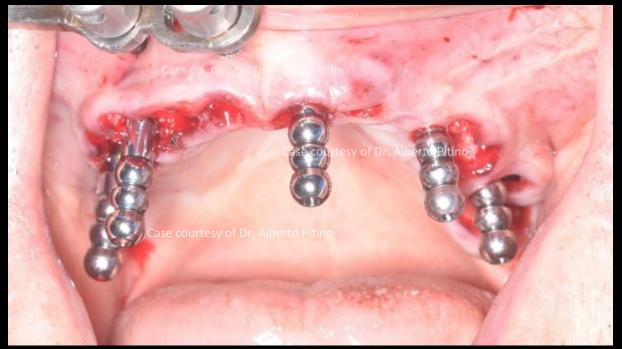

Immediate implant placement with N1[™] implant system with Nobel Biocare Multi-unit Abutment placement

X-Nav FastMap® Scan Body placed on top of Multiunit Abutments*

Phase 1

check-up

InitialDataTreatmentSurgicalPost-surgicalsituationcollectionplanningprocedurescan

FastMap® navigated photogrammetry workflow

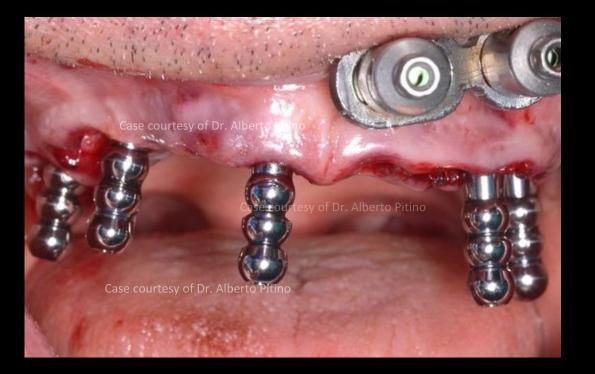

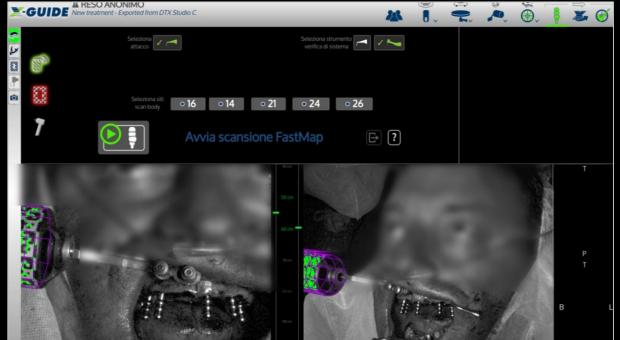

Immediate

provisional

X-Nav FastMap® Scan Body placed on top of Multi-unit Abutments with tracker being kept in situ Reposition the X-Guide® cameras to look into the patient's mouth (between 50-60 cm distance from the patient tracker)

Phase 1

check-up

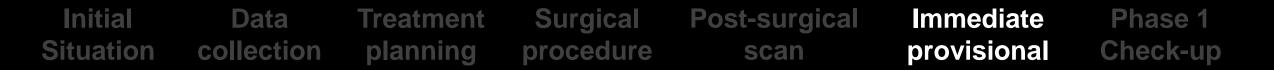

Provisional designed in exocad software and exported to Sprintray RayWare software for nesting

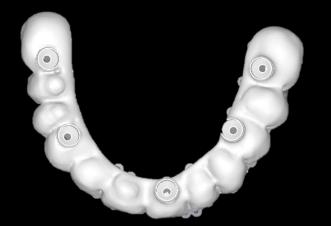

Provisional design imported for nesting

Support pins automatically placed on the occlusal

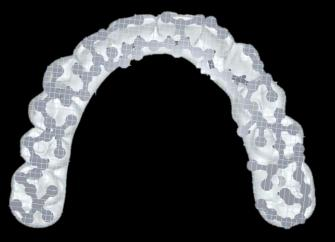

Support pins adjustment to strengthen incisal edge on each tooth cusp

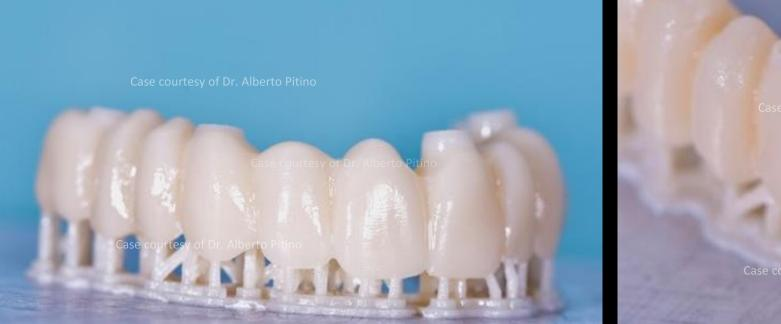

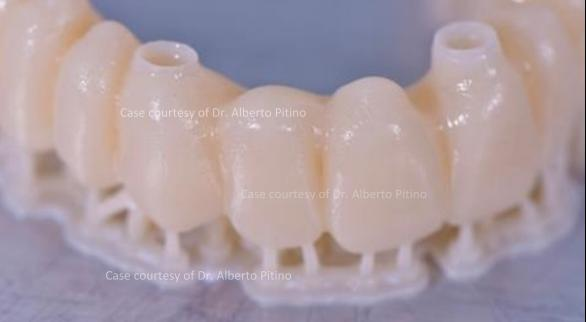

Provisional printed on SprintRay printer using OnX Tough 2 resin (Shade A2) Provisional printed on SprintRay printer using OnX Tough 2 resin (Shade A2)

Case courtesy of Dr. Alberto Pitino 21

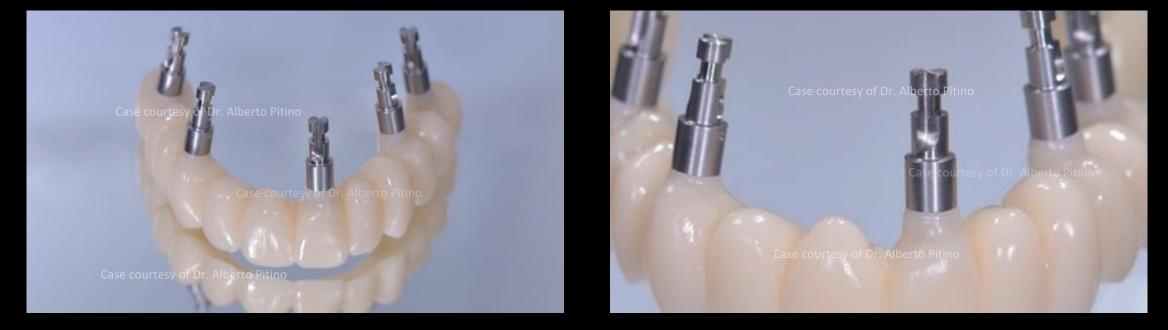

Provisional finalized – stained & glazed

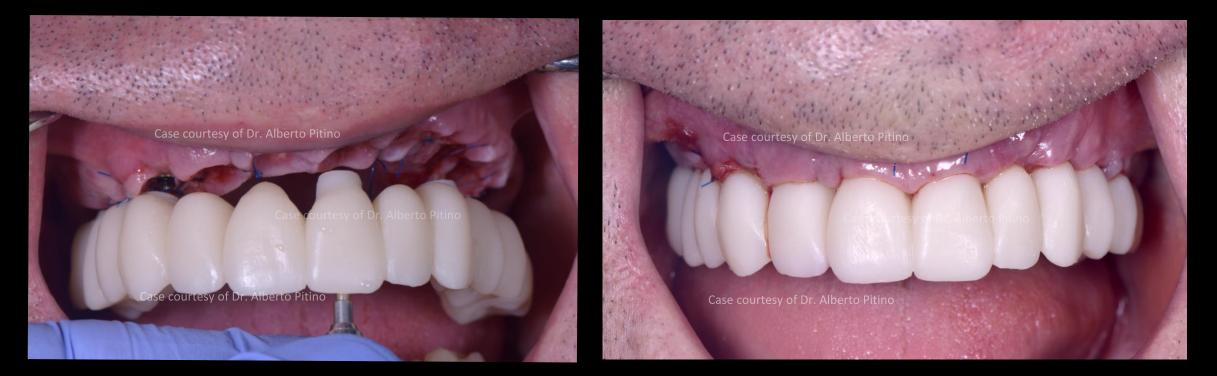

Provisional placed in situ in maxilla

Seating verified

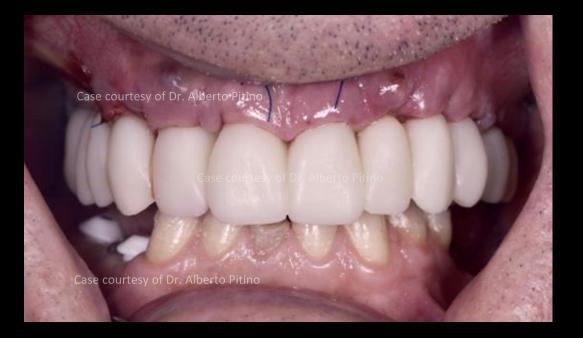

Bite verified

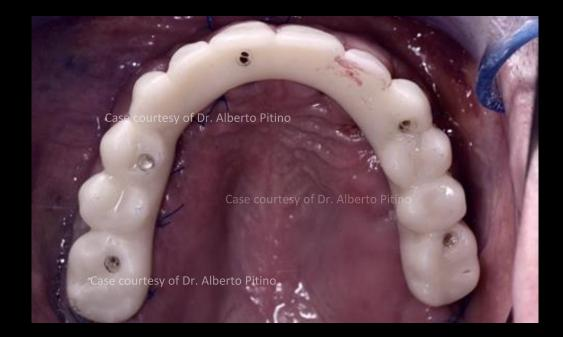

Occlusal view of provisional in situ





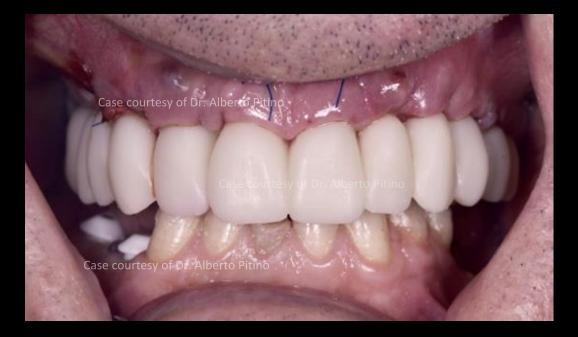

Provisional in situ

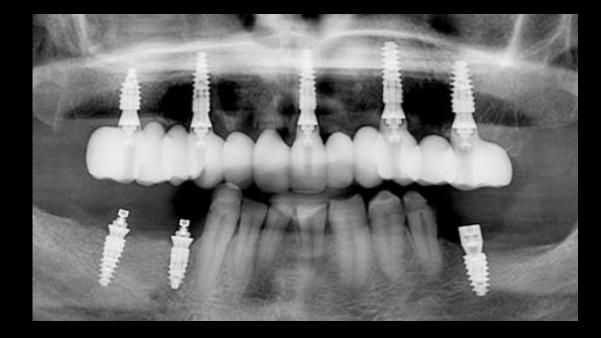

Verify seating of provisional (X-Ray taken at day of surgery)

Case courtesy of Dr. Alberto Pitino



GMT91075 Nobel Biocare Services AG, 2024. All rights reserved. Distributed by: Nobel Biocare. Nobel Biocare, the Nobel Biocare logotype and all other trademarks are, if nothing else is stated or is evident from the context in a certain case, trademarks of Nobel Biocare. Please refer to nobelbiocare.com/trademarks for more information. Product images are not necessarily to scale. All product images are for illustration purposes only and may not be an exact representation of the product. Please contact the local Nobel Biocare sales office for current product assortment and availability. Disclaimer: For prescription use only. Caution: Federal (United States) law or the law in your jurisdiction may restrict this device to sale by or on the order of a licensed clinician, medical professional or physician. See Instructions For Use for full prescribing information, including indications, contraindications, warnings and precautions. OCS-B (Nibec Co., Ltd.) is distributed as creosTM xenogain since September 2016. Legal Manufacturer: Nibec Co., Ltd. Iwol electricity-electronic Agro-industrial Complex, 116 Bamdi-gil, Iwol-myeon, Jincheon-gun, Chungcheongbuk-do, 27816 Korea. Nobel Biocare does not take any liability for any injury or damage to any person or property arising from the use of this clinical case. This clinical case is not intended to recommend any measures, techniques, procedures or products, or give advice, and is not a substitute for medical training or your own clinical judgement as a healthcare professional. Viewers should never disregard professional medical advice or delay seeking medical treatment because of something they have seen in this clinical case. Full procedure is not shown. Certain sequences have been cut.